AROJU DAKSHINAMURTHY 15/03/2021 16:09:17

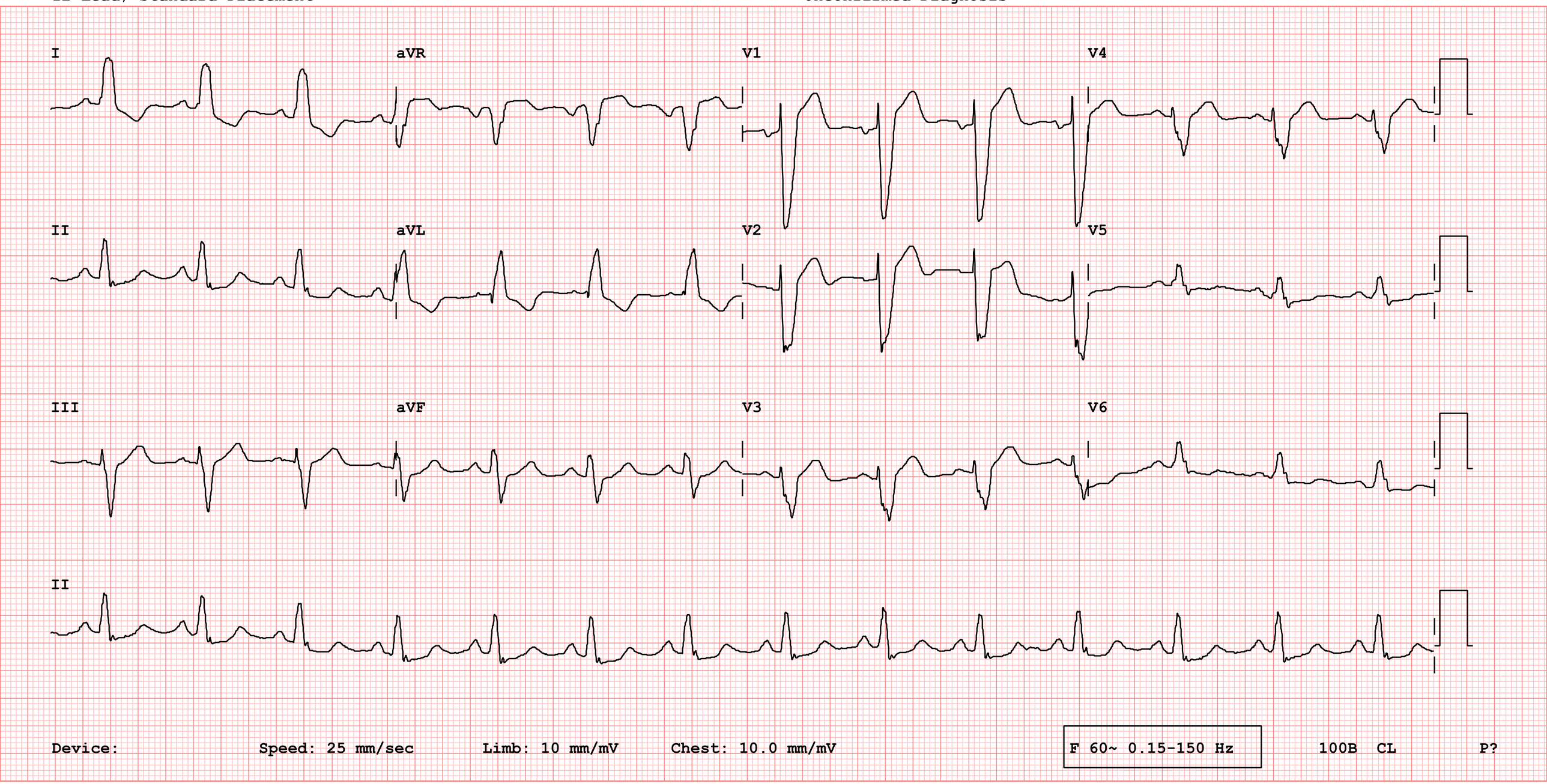
65 Years Male SRINIVASA HEART CENTRE,HNK,WGL.

Rate	85	. SINUS RHYTHM	normal P axis, V-rate 50- 99
RR	706	. PROBABLE LEFT ATRIAL ENLARGEMENT	P >50mS, <-0.10mV V1
PR	150	. LEFT BUNDLE BRANCH BLOCK	QRSd>120, broad/notched R
QRSD	146	. BASELINE WANDER IN LEAD(S) V1,V6	
QT	382		
QTcB	455		
QTcF	429		
--AXIS--			
P	49		
QRS	-4		
T	141		

- ABNORMAL ECG -

12 Lead; Standard Placement

Unconfirmed Diagnosis



Device: Speed: 25 mm/sec Limb: 10 mm/mV Chest: 10.0 mm/mV F 60~ 0.15-150 Hz 100B CL P?